Labeled Spinal Nerves and Plexuses Model



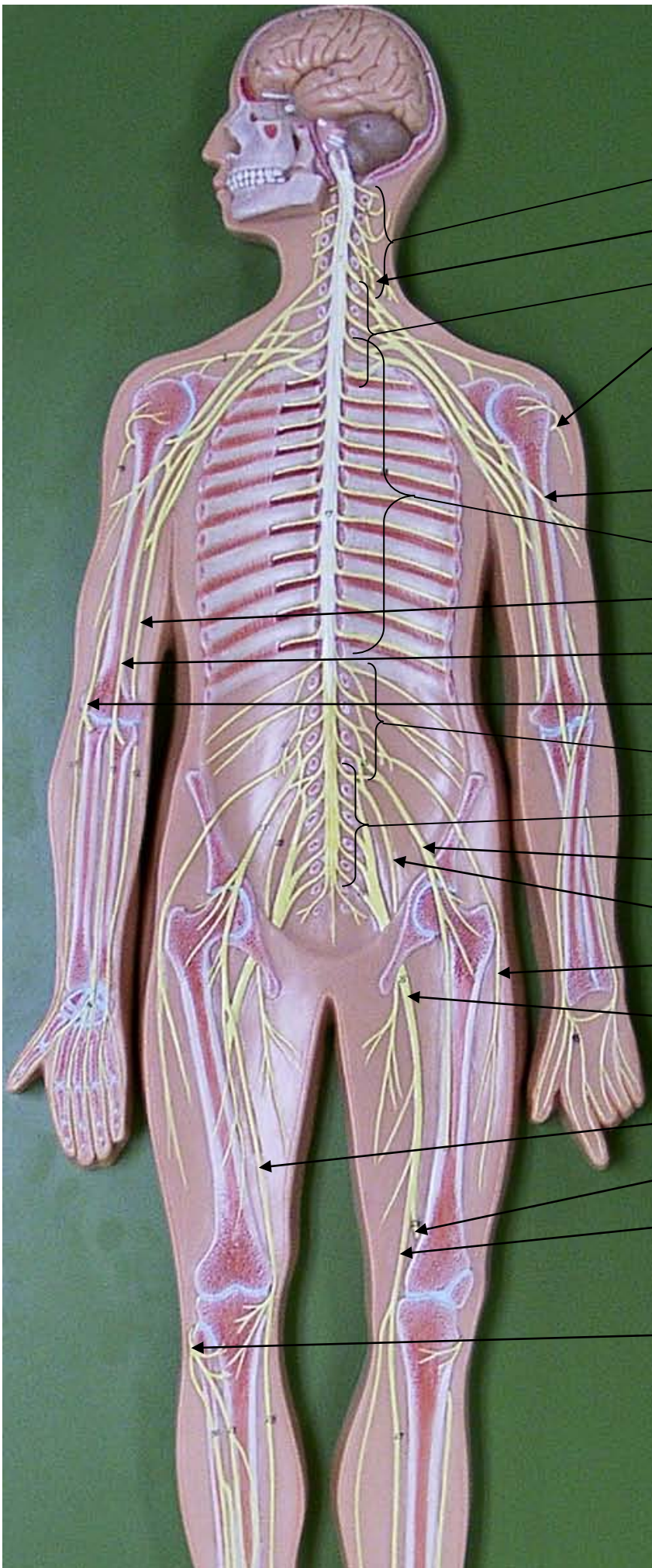

CERVICAL PLEXUS

PHRENIC NERVE

BRACHIAL PLEXUS

AXILLARY NERVE

MUSCULOCUTANEOUS NERVE

THORACIC SPINAL NERVES

ULNAR NERVE

MEDIAN NERVE

RADIAL NERVE

LUMBAR PLEXUS

SACRAL PLEXUS

FEMORAL NERVE

OBTURATOR NERVE

LATERAL FEMORAL CUTANEOUS NERVE

SCIATIC NERVE

SAPHENOUS NERVE

COMMON FIBULAR NERVE

TIBIAL NERVE

COMMON FIBULAR NERVE